

BIOL01113 Pre-Lab Project 9

Aidan Sharpe

March 31st, 2025

External

1. Sclera
2. Cornea
3. Optic nerve
4. Adipose (fat)

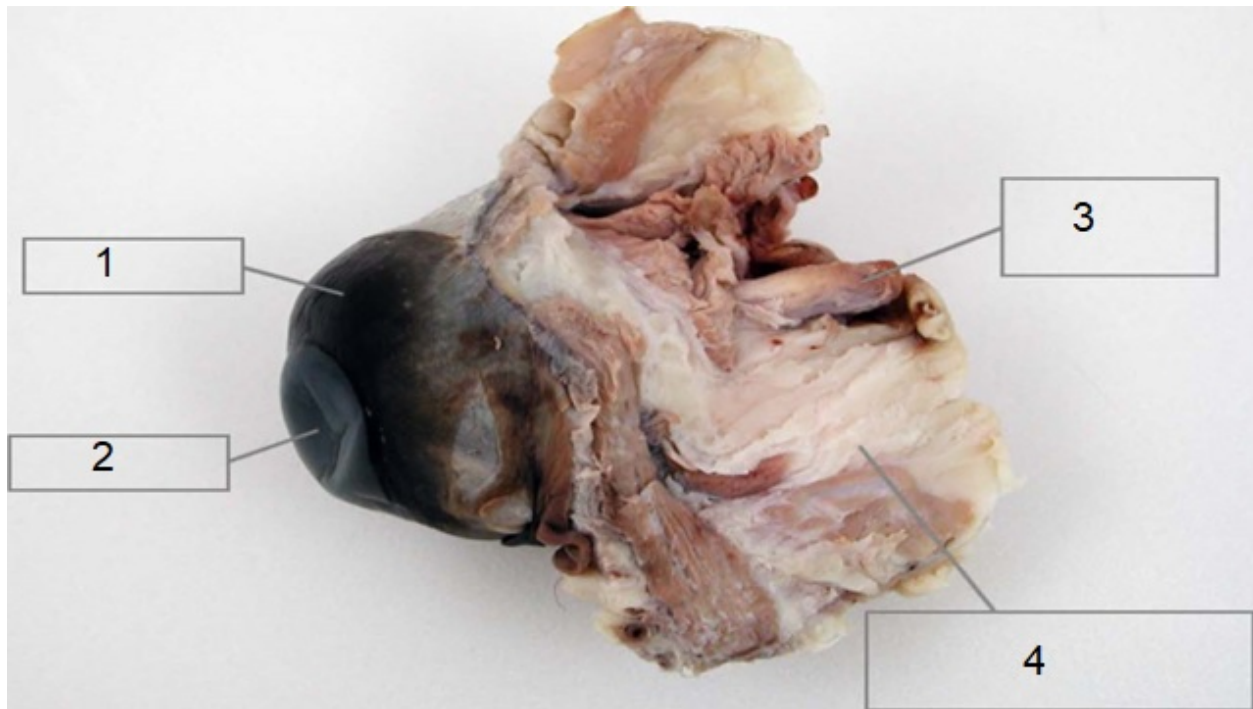

Figure 1: Cow Eye External

Front

5. Ciliary body
6. Iris
7. Pupil
8. Lens

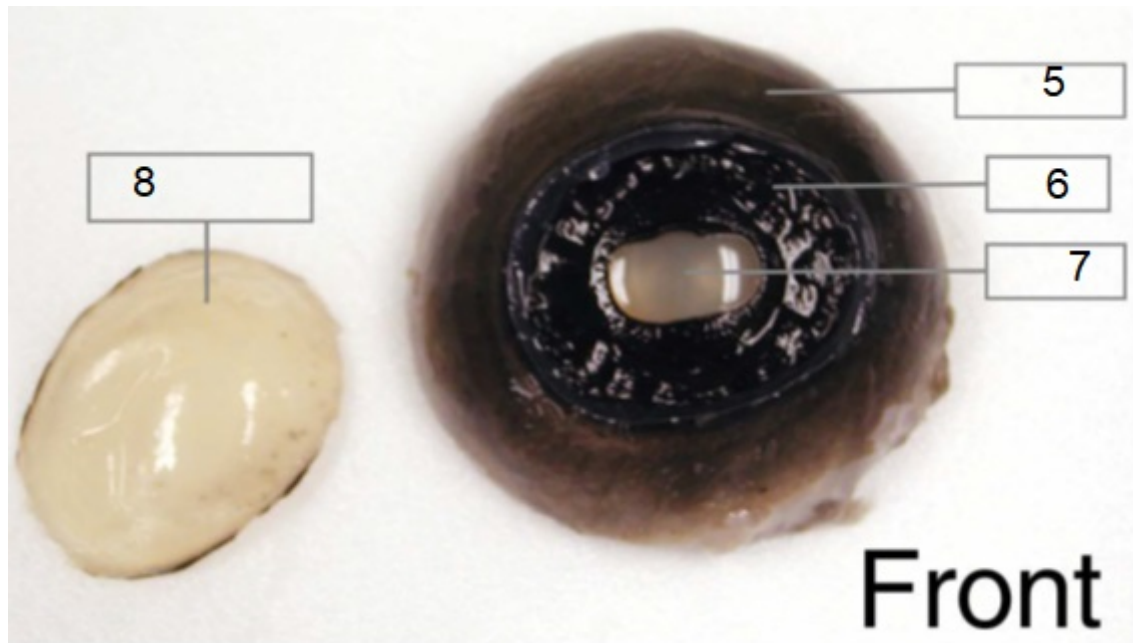

Figure 2: Cow Eye Front

Back

- 9. Sclera
- 10. Choroid
- 11. Optic disc

Figure 3: Cow Eye Back